

## Supplementary data

Supplementary data to this article can be found online at <https://doi.org/10.1016/j.jhep.2021.04.021>

## References

Author names in bold designate shared co-first authorship

- [1] Younossi Z, Anstee QM, Marietti M, Hardy T, Henry L, Eslam M, et al. Global burden of NAFLD and NASH: trends, predictions, risk factors and prevention. *Nat Rev Gastroenterol Hepatol* 2018;15:11–20.
- [2] Sarin SK, Kumar M, Eslam M, George J, Al Mahtab M, Akbar SMF, et al. Liver diseases in the Asia-Pacific region: a lancet Gastroenterology & hepatology commission. *Lancet Gastroenterol Hepatol* 2020;5:167–228.
- [3] Mendez-Sanchez N, Arrese M, Gadano A, Oliveira CP, Fassio E, Arab JP, et al. The Latin American Association for the Study of the Liver (ALEH) position statement on the redefinition of fatty liver disease. *Lancet Gastroenterol Hepatol* 2021;6(1):65–72.
- [4] Valencia-Rodríguez A, Vera-Barajas A, Chávez-Tapia NC, Uribe M, Méndez-Sánchez N. Looking into a new era for the approach of metabolic (dysfunction) associated fatty liver disease. *Ann Hepatol* 2020 May-Jun;19(3):227–229.
- [5] **Eslam M, Newsome PN, Sarin SK, Anstee QM, Targher G, Romero-Gomez M, et al.** A new definition for metabolic dysfunction-associated fatty liver disease: an international expert consensus statement. *J Hepatol* 2020;73(1):202–209.
- [6] **Eslam M, Sanyal AJ, George J.** MAFLD: a consensus-driven proposed nomenclature for metabolic associated fatty liver disease. *Gastroenterology* 2020 Feb 8. <https://doi.org/10.1053/j.gastro.2019.11.312>.
- [7] Shiha G, Korenjak M, Eskridge W, Casanovas T, Velez-Moller P, Höglström S, et al. Redefining fatty liver disease: an international patient perspective. *Lancet Gastroenterol Hepatol* 2021;6(1):73–79.
- [8] Clayton M, Fabrellas N, Luo J, Alghamdi MG, Hafez A, Qadiri TA, et al. From NAFLD to MAFLD: nurse and allied health perspective. *Liver Int* 2021 Apr;41(4):683–691.
- [9] Fouad Y, Gomaa A, Semida N, Ghany WA, Attia D. Change from NAFLD to MAFLD increases the awareness of fatty liver disease in primary care physicians and specialists. *J Hepatol* 2021. S0168-8278(21)00101-X.
- [10] Alem SA, Gaber Y, Abdalla M, Said E, Fouad Y. Capturing patient experience: a qualitative study of change from NAFLD to MAFLD real-time feedback. *J Hepatol* 2021. S0168-8278(21)00034-9.

Nahum Méndez-Sánchez<sup>1,2,\*</sup>

Luis Díaz-Orozco<sup>1,2</sup>

Jacqueline Córdova-Gallardo<sup>2,3</sup>

<sup>1</sup>Liver Research Unit, Medica Sur Clinic & Foundation, Mexico City, Mexico

<sup>2</sup>National Autonomous University of Mexico, Mexico City, Mexico

<sup>3</sup>Department of Hepatology, Service of Surgery and Obesity Clinic, General Hospital “Dr. Manuel Gea González”, Mexico City, Mexico

\*Corresponding author. Address: Liver Research Unit, Medica Sur Clinic & Foundation and Faculty of Medicine, National Autonomous University of Mexico, Puente de Piedra 150. Col. Toriello Guerra, Tlalpan, Mexico City, Mexico. Tel.: (+525) 55424-4629, fax: (+525)55 666-4031.

E-mail addresses: [nmendez@medicasur.org.mx](mailto:nmendez@medicasur.org.mx) or [nah@unam.mx](mailto:nah@unam.mx) (N. Méndez-Sánchez)



## Autoimmune hepatitis developing after coronavirus disease 2019 (COVID-19) vaccine: Causality or casualty?

To the Editor:

Severe acute respiratory syndrome coronavirus 2 (SARS-CoV-2) infection has been associated with the development of autoimmune processes.<sup>1–4</sup> Molecular mimicry has been suggested as a potential mechanism for these associations.<sup>1</sup> In an *in vitro* study, Vojdani *et al.*<sup>5</sup> showed that antibodies against the spike protein S1 of SARS-CoV-2 had high affinity against the following human tissue proteins: transglutaminase 3, transglutaminase 2, anti-extractable nuclear antigen, nuclear antigen, and myelin basic protein. As this is the same viral protein that the vaccine mRNA codes for, it is plausible that these vaccines may unmask autoimmune diseases in predisposed patients. Recently, several cases of immune thrombocytopenia (ITP) developing days after COVID-19 vaccination, have been reported to the Vaccine Adverse Event Reporting System (VAERS), reinforcing the possibility of vaccine-induced autoimmunity.<sup>6</sup>

We have recently treated a 35-year-old Caucasian female in her third month postpartum, who developed autoimmune hepatitis after COVID-19 vaccination. During pregnancy, she was diagnosed with gestational hypertension and started on labetalol 100 mg bid. C-section was performed without any complications,

and patient was discharged from the hospital on labetalol for blood pressure control. She resumed her job as a healthcare provider in mid-December, and received her first dose of Pfizer-BioNTech COVID-19 vaccine on January 4<sup>th</sup>. After 1 week, she started developing generalized pruritus, then choloria, and finally noticed jaundice, presenting to the emergency room on day +13 after COVID-19 vaccination.

She had a normal physical exam, except for scleral icterus, jaundice and palpable hepatomegaly. In the emergency room, laboratories were significant for: bilirubin 4.8 mg/dl, AST 754 U/L, ALT 2,001 U/L, alkaline phosphatase 170 U/L, and ammonium 61 mg/dl. Laboratory results were negative for hepatitis A, B, and C, Epstein-Barr virus (EBV), cytomegalovirus (CMV), herpes simplex virus (HSV) type 1 and 2, and HIV. At the time of submission, HEV had not been tested. Antinuclear antibody (ANA) was positive (1:1,280; homogeneous pattern). Double-stranded DNA antibodies were also positive (1:80). Other antibodies (*i.e.* anti-mitochondrial, anti-smooth muscle, liver-kidney microsomal, antineutrophil cytoplasmic antibodies) were negative. Total IgG was 1,081 mg/dl (normal range: 694–1,618 mg/dl). Ceruloplasmin, transferrin saturation, alpha-1-antitrypsin, TSH, and serum protein electrophoresis were all normal. Abdominal ultrasound with Doppler reported hepatomegaly without cirrhotic morphology, and no intra- or extra-hepatic biliary dilation.

Keywords: SARS-CoV-2; mRNA vaccines; liver injury; coronavirus.

Received 18 March 2021; received in revised form 29 March 2021; accepted 7 April 2021; available online 20 April 2021

<https://doi.org/10.1016/j.jhep.2021.04.003>



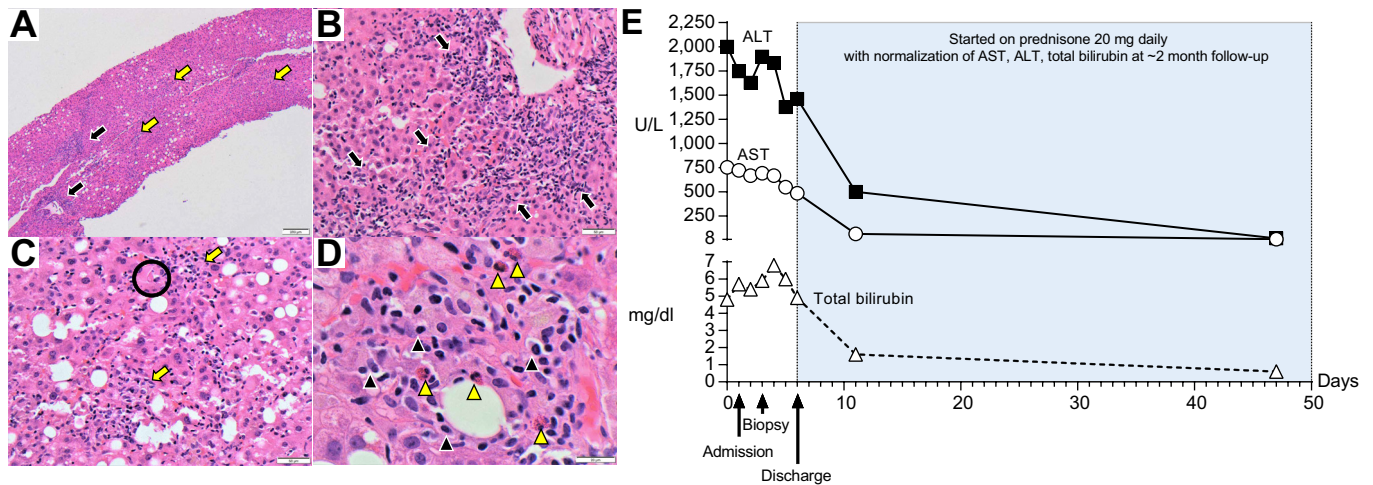

**Fig. 1. Histological (H&E stain) and biochemical findings.** (A) Low-magnification (40x) shows pan-lobular hepatitis (black arrows: portal inflammation and yellow arrows: lobular inflammation). (B) Medium-magnification images (200x) show a portal tract with an intense lymphoplasmacytic infiltrate effacing the interface with rosette formation and (C) lobular activity with scattered hepatocyte necrosis (Black circle: acidophilic bodies). (D) At high magnification (600x), the inflammation consists primarily of lymphocytes with plasma cells (black arrowheads) and eosinophils (yellow arrowheads). (E) Trends of plasma ALT, AST and total bilirubin over time.

Endoscopic ultrasound showed no evidence of biliary lithiasis or biliary dilation, and transduodenal liver biopsies were obtained. In Fig. 1A–D we have included the slides of her liver biopsy and a full description of the histology. Liver biopsy was consistent with drug/toxin related liver injury, autoimmune hepatitis or infectious related etiologies. A PAS-D stain, CMV & HSV 1/2 immunohistochemical stains, EBV by *in situ* hybridization (EBER-ISH) and Grocott methenamine special stain for fungi were all negative. Other than the COVID-19 vaccine and labetalol, no other drugs, herbal supplements or toxins were reported by the patient. The Revised Original Score for autoimmune hepatitis pretreatment was 18 (results >15 suggest definite autoimmune hepatitis). Fig. 1E summarizes plasma ALT, AST, and total bilirubin over time, before and after treatment with prednisone 20 mg daily.

To our knowledge, this is the first reported episode of autoimmune hepatitis developing post-COVID-19 vaccination, raising concern regarding the possibility of vaccine-induced autoimmunity. As causality cannot be proven, it is possible that this association is just coincidental. However, severe cases of SARS-CoV-2 infection are characterized by an autoinflammatory dysregulation that contributes to tissue damage.<sup>1</sup> As the viral spike protein appears to be responsible for this,<sup>1,5</sup> it is plausible that spike-directed antibodies induced by vaccination may also trigger autoimmune conditions in predisposed individuals. In support of this, several cases of ITP have been reported days after COVID-19 vaccination.<sup>6</sup>

Several atypical features of her presentation deserve further discussion. First, immunoglobulin G levels were not elevated as typically reported for autoimmune hepatitis. However, Hartl *et al.* recently reported that ~10% of patients with autoimmune hepatitis had normal immunoglobulin G levels at presentation.<sup>7</sup> Second, histology revealed the presence of eosinophils, which are more commonly seen with drug or toxin induced liver

injury. However, they can be found in cases of autoimmune hepatitis.<sup>8</sup> It is also possible that we could be in the presence of a vaccine-related drug-induced liver injury with features of autoimmune hepatitis, as previously described for nitrofurantoin or minocycline.<sup>9</sup> In line with this, the patient has already started a prednisone taper, as patients with well documented drug-induced AIH do not typically show relapses after steroid discontinuation.<sup>10</sup> Finally, symptoms developed 6 days after vaccination, which instinctively appears as a short period of time. However, latency periods after vaccination of just days have been observed in prior reports.<sup>6,11</sup>

In summary, autoimmune hepatitis developed in a healthy 35-year-old female in her third month postpartum. Whether there exists a causal relationship between COVID-19 vaccination and the development of autoimmune hepatitis remains to be determined. We are hopeful that this manuscript will not discourage healthcare providers from getting and prescribing COVID-19 vaccines, but that it will raise awareness about potential side effects that will likely emerge as we continue to vaccinate more people. Only long-term follow-up of large cohorts of patients receiving the vaccine will answer the question as to whether it increases the risk of autoimmune conditions. Until then, healthcare providers are encouraged to remain vigilant.

#### Financial support

The authors received no financial support to produce this manuscript.

#### Conflict of interests

The authors declare no conflicts of interest that pertain to this work.

Please refer to the accompanying ICMJE disclosure forms for further details.

## Authors' contributions

FB: Patient care, writing of the manuscript, and revision of the final version of the manuscript. SAD: Pathology reading, and revision of the final version of the manuscript. MD: Patient care, and revision of the final version of the manuscript. DMF: Patient care, and revision of the final version of the manuscript.

## Supplementary data

Supplementary data to this article can be found online at <https://doi.org/10.1016/j.jhep.2021.04.003>.

## References

- [1] Ehrenfeld M, Tincani A, Andreoli L, Cattalini M, Greenbaum A, Kanduc D, et al. Covid-19 and autoimmunity. *Autoimmun Rev* 2020;19:102597.
- [2] Zulfiqar AA, Lorenzo-Villalba N, Hassler P, Andres E. Immune thrombocytopenic purpura in a patient with covid-19. *N Engl J Med* 2020;382:e43.
- [3] Bowles L, Platten S, Yartey N, Dave M, Lee K, Hart DP, et al. Lupus anticoagulant and abnormal coagulation tests in patients with covid-19. *N Engl J Med* 2020;383:288–290.
- [4] Toscano G, Palmerini F, Ravaglia S, Ruiz L, Invernizzi P, Cuzzoni MG, et al. Guillain-Barre syndrome associated with SARS-CoV-2. *N Engl J Med* 2020;382:2574–2576.
- [5] Vojdani A, Kharratian D. Potential antigenic cross-reactivity between SARS-CoV-2 and human tissue with a possible link to an increase in autoimmune diseases. *Clin Immunol* 2020;217:108480.
- [6] Lee EJ, Cines DB, Gernsheimer T, Kessler C, Michel M, Tarantino MD, et al. Thrombocytopenia following pfizer and moderna SARS-CoV-2 vaccination. *Am J Hematol* 2021 Feb 19. <https://doi.org/10.1002/ajh.26132>.

- [7] Hartl J, Miquel R, Zachou K, Wong GW, Asghar A, Pape S, et al. Features and outcome of AIH patients without elevation of IgG. *JHEP Rep* 2020;2:100094.
- [8] Tiniakos DG, Brain JG, Bury YA. Role of histopathology in autoimmune hepatitis. *Dig Dis* 2015;33(Suppl 2):53–64.
- [9] de Boer YS, Kosinski AS, Urban TJ, Zhao Z, Long N, Chalasani N, et al. Features of autoimmune hepatitis in patients with drug-induced liver injury. *Clin Gastroenterol Hepatol* 2017;15:103–112. e2.
- [10] Bjornsson ES, Bergmann O, Jonasson JG, Grondal G, Gudbjornsson B, Olafsson S. Drug-induced autoimmune hepatitis: response to corticosteroids and lack of relapse after cessation of steroids. *Clin Gastroenterol Hepatol* 2017;15:1635–1636.
- [11] Agmon-Levin N, Kivity S, Szyper-Kravitz M, Shoenfeld Y. Transverse myelitis and vaccines: a multi-analysis. *Lupus* 2009;18:1198–1204.

Fernando Bril<sup>1\*</sup>

Sameer Al Diffalha<sup>2</sup>

Mark Dean<sup>1</sup>

David M. Fettig<sup>3</sup>

<sup>1</sup>Internal Medicine, Department of Medicine, University of Alabama at Birmingham, Birmingham, AL, USA

<sup>2</sup>Division of Anatomic Pathology, Department of Pathology, University of Alabama at Birmingham, Birmingham, AL, USA

<sup>3</sup>Division of Gastroenterology, Hepatology and Nutrition, Department of Medicine, University of Alabama at Birmingham, Birmingham, AL, USA

\*Corresponding author. Address: Internal Medicine, Department of Medicine, University of Alabama at Birmingham, Birmingham, AL, USA; Tel.: 205-934-2490.

E-mail address: [fbril@uab.edu](mailto:fbril@uab.edu) (F. Bril)



## Let's leverage SARS-CoV2 vaccination to screen for hepatitis C in Spain, in Europe, around the world

To the Editor:

Since 2015, Spain has had a national strategic plan for tackling HCV and has been recognised as one of the best positioned countries in the world for achieving HCV elimination.<sup>1</sup> Its innovative strategies (e.g. one-step diagnosis, alert systems from microbiology laboratories, point-of-care diagnostics and simplified patient care pathways) have substantially decreased the delay between diagnosis and treatment by greatly improving linkage to care through more patient-centred approaches. At the start of 2020, HCV elimination appeared to be within grasp, but the COVID-19 pandemic has derailed this progress in Spain and the rest of the world.<sup>2</sup> In addition, the SARS-CoV-2 infection has exacerbated health inequalities<sup>3</sup>; and many HCV patients are marginalized and thus highly vulnerable.

The real impact of the COVID-19 pandemic remains unknown but HCV programmes, from micro-elimination efforts to larger awareness campaigns, have come to a standstill. We read with interest the article by Blach *et al.* evaluating the impact of COVID-

19 on global HCV elimination efforts.<sup>4</sup> Based on mathematical modelling, the authors suggest that a 1-year hiatus in HCV elimination programmes could result in 72,300 excess liver-related deaths and 44,800 excess liver cancers globally over the next 10 years. Along this line, Buti *et al.* have recently modelled the magnitude of the impact in Spain on HCV burden of the delay in its diagnosing and treating, also showing a marked increase in HCV-related morbidity-mortality.<sup>5</sup> Blach *et al.* conclude that attention should shift back to hepatitis programming as soon as it becomes safe to do so.<sup>4</sup> We believe that that time is now and we must and can combat the dual threats of SARS-CoV-2 and HCV infection jointly, as has recently been suggested.<sup>6</sup>

The majority of the European population will be vaccinated against SARS-CoV-2 by the end of 2021. This presents a window of opportunity to combine HCV detection with COVID-19 vaccination efforts and may allow us to hit two targets with one shot: eliminate a slow and deadly epidemic, HCV; and mitigate a fast and deadly pandemic, COVID-19. Thanks to HCV point-of-care tests, in particular dried-blood-spots, this approach does not involve major logistical issues or major additional costs to vaccination campaigns. Indeed, HCV screening strategies have been shown to be cost-effective across all age cohorts.<sup>7</sup> The 15–20 minutes that patients wait after vaccination is an ideal time

Keywords: COVID-19; SARS-CoV2 vaccination; Viral hepatitis elimination; hepatitis C screening.

Received 5 January 2021; received in revised form 21 February 2021; accepted 1 March 2021; available online 20 March 2021

<https://doi.org/10.1016/j.jhep.2021.03.009>